

SIX-MONTH-OLD FOETUS SHOWING BONE DEVELOPMENT
Twentieth century



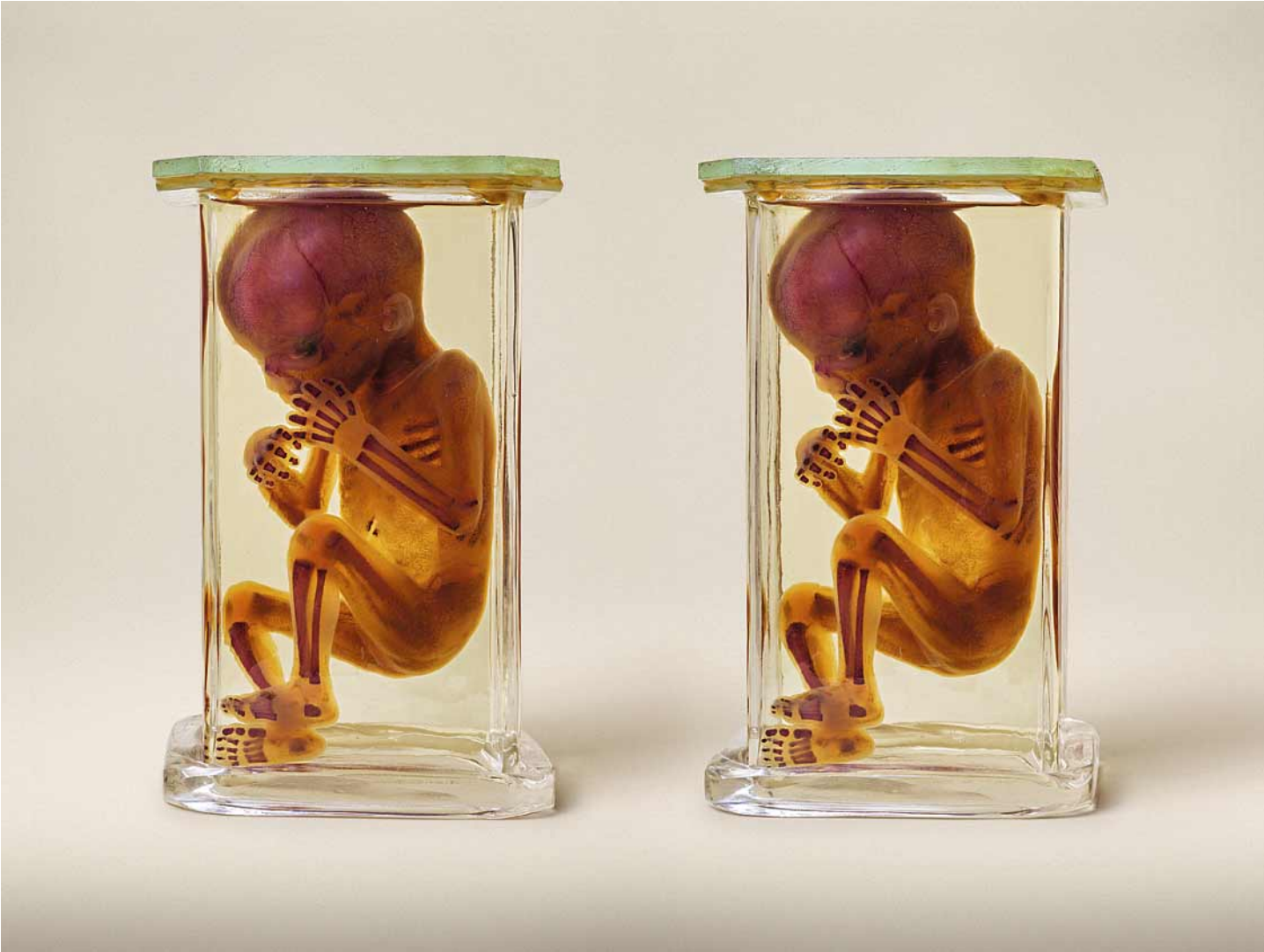

SKELETON OF A FOETUS WITH SIRENOMELIA
Before 1850



SIX-MONTH-OLD FOETUS IN UTERUS

1898



TRIPLETS

1937



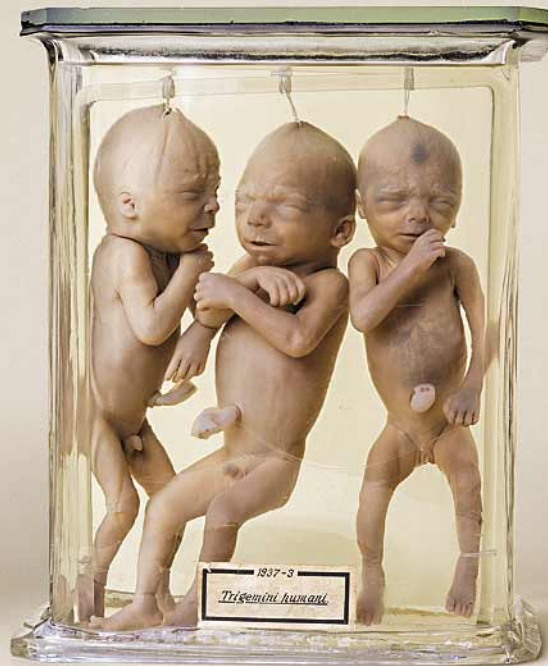

HEAD AND BRAIN OF AN EIGHT-MONTH-OLD FOETUS

1902



CONJOINED TWINS
Between 1850 and 1880

